

BLSi

Better Lesional Site Identification



MARK

Lesion



MAGNIFY

Close-up photo



MAP

1+ anatomic landmark



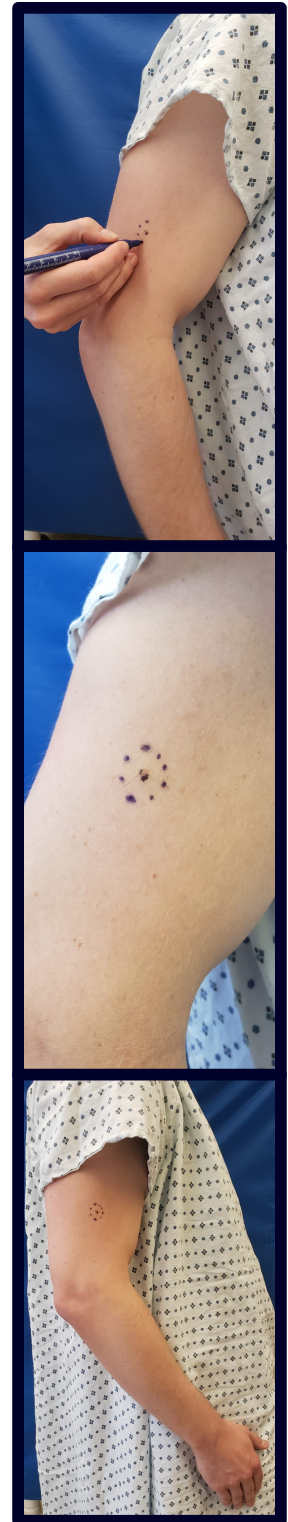

Help us improve!
Point your camera
here:



This work is licensed under a Creative Commons Attribution license.
Please give credit to UCSF Dermatology Quality Improvement with a
link to <https://ucsftelederm.org>

UCSF Department of
Dermatology